# Original Article

## Idiopathic pulmonary fibrosis and emphysema in smokers\*

Fibrose pulmonar idiopática simultânea a enfisema em pacientes tabagistas

Denise Rossato Silva<sup>1</sup>, Marcelo Basso Gazzana<sup>2</sup>, Marli Maria Knorst<sup>3</sup>, Sérgio Saldanha Menna Barreto<sup>4</sup>

## Abstract

**Objective:** To describe the clinical and functional findings recently reported in the medical literature for patients diagnosed with emphysema involving the upper lobes and idiopathic pulmonary fibrosis (IPF) involving the lower lobes. **Methods:** Eleven patients with emphysema and IPF were identified retrospectively. All of the patients underwent high-resolution computed tomography of the lung and pulmonary function tests. **Results:** Of the 11 patients, 8 were male and 3 were female. The mean age was  $70.7 \pm 7.2$  years (range, 61-86 years). All of the patients were smokers (mean smoking history,  $61.5 \pm 43.5$  pack-years). The mean values of forced vital capacity (FVC), forced expiratory volume in one second (FEV<sub>1</sub>) and FEV<sub>1</sub>/FVC were  $72.1 \pm 12.7\%$ ,  $68.2 \pm 11.9\%$  and  $74.4 \pm 10.8$ , respectively. Lung volumes were normal in 7 patients. A restrictive pattern was observed in 3 patients, and hyperinflation was present in one. The diffusing capacity was moderately-to-severely reduced in all of the patients (mean,  $27.7\% \pm 12.9\%$  of predicted). Ten of the 11 patients performed the six-minute walk test. The mean distance covered was  $358.4 \pm 143.1$  m, and 9 of the 10 patients presented desaturation  $\geq 4\%$ . Echocardiographic findings suggestive of pulmonary hypertension were present in 4 patients (mean systolic pulmonary artery pressure, 61.8 mmHg; range, 36-84 mmHg). **Conclusions:** The concomitant presence of emphysema and IPF causes characteristic changes on pulmonary function tests. The most significant finding is a discrepancy between diffusing capacity and spirometry results.

Keywords: Pulmonary emphysema; Pulmonary fibrosis; Lung Diseases, interstitial; Anoxia; Hypertension, pulmonary.

## Resumo

**Objetivo:** Descrever os achados clínicos e funcionais de pacientes com enfisema em lobos superiores e fibrose pulmonar idiopática (FPI) em lobos inferiores, recentemente descrita na literatura. **Métodos:** Um grupo de 11 pacientes com a presença simultânea de enfisema e FPI foi identificado retrospectivamente. Todos os pacientes realizaram tomografia computadorizada de tórax com alta resolução e provas de função pulmonar. **Resultados:** Entre os 11 pacientes identificados, havia 8 homens e 3 mulheres, com média de idade de 70,7 ± 7,2 anos (variação, 61-86 anos). Todos os pacientes eram tabagistas (carga tabágica,  $61,5 \pm 43,5$  anos-maço). As médias da capacidade vital forçada (CVF), do volume expiratório forçado no primeiro segundo (VEF<sub>1</sub>) e da relação VEF<sub>1</sub>/CVF foram 72,1% ± 12,7%,  $68,2\% \pm 11,9\%$  e 74,4 ± 10,8, respectivamente. Os volumes pulmonares foram normais em 7 pacientes. Um padrão restritivo foi observado em 3 pacientes (média, 27,7% ± 12,9% do previsto). No teste da caminhada de seis minutos, realizado por 10 pacientes, a distância caminhada média foi de 358,4 ± 143,1 m, ocorrendo dessaturação ≥ 4% em 9 pacientes. Achados ecocardiográficos sugestivos de hipertensão pulmonar estavam presentes em 4 pacientes (média da pressão sistólica da artéria pulmonar, 61,8 mmHg; variação, 36-84 mmHg). **Conclusões:** A presença simultânea de enfisema e FPI causa alterações características nas provas de função pulmonar. O achado mais importante é a discrepância entre a capacidade de difusão e difusão pulmonar. O achado mais importante é a discrepância entre a capacidade de difusão pulmonar.

Descritores: Enfisema pulmonar; Fibrose pulmonar; Doenças pulmonares intersticiais; Anóxia; Hipertensão pulmonar.

<sup>\*</sup> Study carried out in the Porto Alegre Hospital de Clínicas, Porto Alegre, Brazil.

<sup>1.</sup> Resident Physician in the Pulmonology Sector of the Porto Alegre Hospital de Clínicas, Porto Alegre, Brazil.

<sup>2.</sup> Attending Physician in the Pulmonology Sector of the Porto Alegre Hospital de Clínicas, Porto Alegre, Brazil.

<sup>3.</sup> Associate Professor in the Department of Internal Medicine. Universidade Federal do Rio Grande do Sul – UFRGS, Federal University of Rio Grande do Sul – School of Medicine, Porto Alegre, Brazil.

<sup>4.</sup> Full Professor in the Department of Internal Medicine. Universidade Federal do Rio Grande do Sul – UFRGS, Federal University of Rio Grande do Sul – School of Medicine, Porto Alegre, Brazil.

Correspondence to: Marli Maria Knorst. Serviço de Pneumologia, Hospital de Clínicas de Porto Alegre, Rua Ramiro Barcelos, 2350, 2º andar, CEP 90035-003, Porto Alegre, RS, Brasil.

Tel 55 51 2101-8241. Email: mmknorst@terra.com.br

Financial support: None.

Submitted: 6 September 2007. Accepted, after review: 8 February 2008.

#### Introduction

Smoking is a major cause of morbidity and premature death. In Brazil, it is estimated that there are 200,000 smoking-related deaths annually.<sup>(1)</sup> Among the most common effects of smoking are chronic obstructive pulmonary disease (COPD) and bronchogenic carcinoma. In 1990, COPD was the sixth leading cause of death worldwide. However, it may become the third leading cause of death by 2020, despite public health interventions.<sup>(2)</sup> In Latin America, COPD-related deaths increased approximately 65% in the last decade.<sup>(3)</sup>

Interstitial lung diseases, such as respiratory bronchiolitis-associated interstitial lung disease, desquamative interstitial pneumonia, and Langerhans-cell histiocytosis, have also been associated with smoking.<sup>(4,5)</sup> The role of smoking in these diseases is suggested by the clinical and radiological improvement that can occur after smoking cessation, as well as by the presence of combinations of these diseases in the same patient. The co-existence of the three patterns in the same patient has been previously reported.<sup>(5,6)</sup>

Smoking also seems to be a risk factor for the development of idiopathic pulmonary fibrosis (IPF). The prevalence of tobacco use in IPF ranges from 41% to 83%, depending on the case definition used in the studies.<sup>(6,7)</sup> In one case-control study, smoking was identified as a potential risk factor for IPF (OR = 1.6).<sup>(8)</sup>

Some cases of emphysema in the upper lobes and pulmonary fibrosis in the lung bases were recently described. These patients present normal spirometry results or mild airway obstruction, and relatively preserved pulmonary volumes, however, with a severe reduction in the diffusing capacity of the lung for carbon monoxide (DLCO). In addition, severe hypoxemia and pulmonary hypertension (PH) may be found.<sup>(9)</sup>

In the present study, we describe the clinical and functional aspects of 11 patients with emphysema and IPF.

#### Methods

A retrospective case study was carried out involving patients with concomitant emphysema and IPF, treated in the pulmonology outpatient clinic of a university hospital. The study was approved by the ethics in research committee of the institution. Patients having received a clinical and radiological diagnosis of concomitant emphysema and IPF were included in the study. The IPF diagnosis was based on the criteria established by the American Thoracic Society and the European Respiratory Society.<sup>(10)</sup> The major criteria are as follows: the exclusion of other known causes of interstitial lung disease, such as drug toxicity, environmental exposure, and collagen-related diseases; abnormal pulmonary function, with evidence of restriction, that is, reduced vital capacity, often with higher forced expiratory volume in one second/forced vital capacity (FEV,/FVC) ratios or decreased gas exchange-increased alveolararterial oxygen gradient, decreased arterial oxygen tension (PaO<sub>2</sub>), at rest or after exercise, or decreased DLCO; reticular abnormalities in both lung bases with minimal areas of ground-glass opacity seen on high-resolution computed tomography (HRCT); and transbronchial biopsy (TBB) or bronchoalveolar lavage (BAL) with characteristics that do not suggest an alternative diagnosis. The minor criteria are age > 50 years, unexplained insidious onset of dyspnea on exertion, duration of disease > 3 months and inspiratory crackling rales in both lung bases. In immunocompetent adults, the presence of all major criteria, as well as at least three of the four minor criteria, allows the clinical and radiological diagnosis of IPF.

The tomographic diagnosis of emphysema was based on the following findings: well-delineated areas of low attenuation (in comparison with contiguous areas of normal lung), surrounded by a very thin wall (<1 mm) or without a wall, or multiple bullae (>1 cm) predominantly in the upper lobes.<sup>(11)</sup> The tomographic definition of IPF was based on the following criteria: diffuse parenchymatous pulmonary disease with significant pulmonary fibrosis, defined as reticular opacities predominant in the lung periphery or bases, honeycombing; architectural distortion/traction bronchiectasis or bronchiolectasis; ground-glass opacities or areas of alveolar consolidation might be seen in conjunction, but should not be prominent.<sup>(12)</sup> The tomography scans of the chest were reviewed by two of the authors at the time of the evaluation for inclusion in the study. The descriptions of the tomographic findings were based on radiological charts.

The exclusion criteria used in this study were as follows: other idiopathic interstitial pneumonias; collagen-related diseases; immunodeficiencies; drug-induced pulmonary disease; pneumoconioses; hypersensitivity pneumonia; sarcoidosis; pulmonary histiocytosis; lymphangiomatosis; and eosinophilic pneumonia.

All patients were submitted to pulmonary function tests (spirometry with bronchodilator, pulmonary volumes and capacities measured by plethysmography and DLCO) according to guidelines for pulmonary function tests from the Brazilian Thoracic Association.<sup>(13)</sup> The reference values for the Brazilian population were used in this study.<sup>(14-16)</sup>

Data collected from medical charts included smoking history, comorbidities, body mass index, occupational/environmental exposure, symptoms of gastroesophageal reflux, drug use, home oxygen therapy, and degree of dyspnea measured using the Modified Medical Research Council Dyspnea Scale (MMRC).<sup>(17)</sup> In addition, data from other complementary tests were collected. Such data included the results of six-minute walk tests, blood gas analyses, echocardiograms, right heart catheterizations, and bronchoscopic examinations. Data registered during the most recent medical appointment, as well as most recent additional examinations, were used in this study.

Data were inserted and analyzed in a database using the program Microsoft Excel XP<sup>\*</sup>. A descriptive analysis of the variables under study was performed. Quantitative data are presented as mean  $\pm$  standard deviation. Qualitative data are expressed as absolute numbers and percentages.

#### Results

The principal characteristics of the patients are shown in Table 1. Of the 11 patients, 8 were male. The mean age was 70.7  $\pm$  7.2 years (range, 61-86 years). All patients were smokers. The mean tobacco intake was 61.5  $\pm$  43.5 pack-years (range, 25-174 pack-years). The mean body mass index was 26.5  $\pm$  4.6 kg/m<sup>2</sup> (range, 22.0-38.7 kg/m<sup>2</sup>). In the final appointment, the mean dyspnea score (MMRC scale) was 1.7  $\pm$  1.4. Of the 11 patients, 8 presented digital clubbing and 1 used home oxygen therapy. All patients used bronchodilators regularly. Other drugs used were hydrochlorothiazide, furosemide, captopril (5 patients) and citalopram (1 patient). Gastroesophageal reflux was present in 1 patient who used omeprazole regularly. The time between the onset of symptoms and diagnosis was  $14.4 \pm 14.9$  months (range, 3 months to 3 years). The mean time since diagnosis was  $3.0 \pm 2.3$  years. In 9 cases, the diagnosis of emphysema and fibrosis was concomitant. Of the other 2 cases, 1 was initially diagnosed with fibrosis, and 1 was initially diagnosed with emphysema.

According to reference equations for the Brazilian population, the mean FVC (predicted %), FEV<sub>1</sub> (predicted %) and FEV<sub>1</sub>/FVC ratio were 72.1%  $\pm$  12.7%, 68.2%  $\pm$  11.9% and 74.4  $\pm$  10.8, respectively. The pulmonary volumes were normal in 7 of the 11 patients; mild hyperinflation (total lung capacity, 124.3% of predicted) was detected in 1 patient. Pulmonary restriction was demonstrated in the remaining 3 patients, with total lung capacity ranging from 65.1% to 80.0% of predicted, and residual volume ranging from 83.7% to 131.7% of predicted. The DLCO (% predicted) showed a severe decrease in 8 cases and a moderate decrease in 3 patients, with a mean of 27.7  $\pm$  12.9%.

On chest X-rays and HRCT scans, all patients presented findings consistent with emphysema and IPF (Figures 1 and 2). Radiotransparent areas were seen in the upper lobes on X-rays in all cases. Reticular opacities were present in the lung bases in 6 cases. All but 2 patients presented honeycombing. Areas of attenuation appeared as ground-glass opacities in 4 cases. Traction bronchiectasis was described in 3 of the 11 cases. Of the total number of patients in this study, 5 presented a  $PaO_2 < 70$  mmHg at rest, which was determined by arterial blood gas analysis on room air. The mean pH, arterial carbon dioxide tension, bicarbonate, PaO<sub>2</sub>, and arterial oxygen saturation were 7.44  $\pm$  0.03, 32.8  $\pm$  6.7 mmHg,  $21.5 \pm 3.6 \text{ mmol/L}, 68.9 \pm 11.9 \text{ mmHg}, \text{ and } 94.2\%$  $\pm$  3.3%, respectively. None of the patients presented hypercapnia.

The six-minute walk test was performed by 10 patients–1 patient did not perform the test due to difficulty in walking. The mean distance walked was  $358.4 \pm 143.1$  m, and 9 patients presented desaturation  $\geq 4\%$  during the test. The mean peripheral oxygen saturation was  $94.8\% \pm 2.4\%$  before the test and  $86.2\% \pm 6.6\%$  after the test. The mean initial heart rate was  $83.9 \pm 18.8$  bpm, and the mean final heart rate was  $110.6 \pm 21.2$  bpm. The initial respiratory rate was  $24.5 \pm 6.5$  breaths/min, and the final respiratory rate was  $35.2 \pm 7.1$  breaths/min.

מחרוור	ueriuer/Age (years)	Patient Gender/Age Smoking (years) (pack-years)	FVC, % (L)	(L) FEV <sub>1</sub> , % (L) FEV <sub>1</sub> /FVC	FEV <sub>1</sub> /FVC	TLC, % (L)	RV, % (L)	DLCO, % (mL/min/ mmHg)	Distance covered on the 6MWT (m)	Desaturation during the 6MWT (%)	PaO <sub>2</sub> at rest (mmHg)
-	M/61	40	68.4 (2.75)	70.2 (2.26)	82.1	80.6 (4.75)	102 (2.01)	17 (5.25)			48.0
2	M/64	45	84.7 (3.54)	89.4 (2.94)	83.1	87.9 (5.59)	89.9 (1.88)	49.2 (15.6)	513	0	94.4
c	F/69	4 3	49.7 (1.46)	44.8 (1.08)	74.0	80 (3.24)	131.7 (1.66)	20.7 (4.41)	108	6	57.3
4	M/72	100	78.4 (3.12)	72.9 (2.23)	71.4	83.3 (5.30)	76.9 (1.70)	26.7 (8.2)	462	13	74.2
5	F/75	54	73.1 (2.77)	55.4 (1.6)	57.8	119.1 (6.18)	171.8 (3.11)	38.1 (9.25)	395	7	71.2
9	M/70	37	78.3 (2.99)	81.8 (2.43)	81.3	81 (4.96)	85.9 (1.84)	9.2 (2.79)	351	15	68.1
7	M/75	112	60.4 (2.49)	62.1 (1.93)	77.5	75.5 (5.42)	121.8 (2.91)	40.9 (13.3)	307	4	70.9
8	M/74	174	57.9 (2.28)	70.1 (2.11)	92.5	65.1 (4.29)	83.7 (1.90)	16.7 (5.19)	248	=	71.7
6	M/86	25	75.9 (2.52)	65.9 (1.62)	64.3	109.2 (6.17)	154.4 (3.52)	18.3 (4.92)	211	13	57.9
10	F/61	39	71.7 (2.56)	67 (1.95)	75.6	100.9 (4.73)	153.8 (2.17)	42.6 (10)	417	3	75.7
Ξ	M/71	71	94.5 (3.64)	70.8 (2.11)	58.4	124.3 (7.46)	178.9 (3.81)	25.6 (7.65)	572	=	68.5

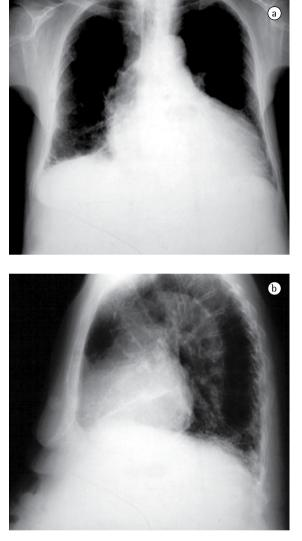

**Figure 1** – Anteroposterior (a) and lateral (b) chest X-ray of a 69-year-old woman, showing hypertransparent areas and reduced vascularization in the upper lung lobes, combined with reticular pattern in the lower lobes, as well as heart enlargement due to right heart enlargement.

All patients underwent transthoracic echocardiography. Due to the absence of tricuspid regurgitation, the pulmonary artery systolic pressure (PASP) could not be estimated in 4 patients. In those patients, the mean right ventricle diameter was  $1.7 \pm 0.3$  cm. Of the remaining 7 patients, 3 presented PSAP  $\leq$  35 mmHg. In the other 4 cases, PSAP was > 35 mmHg (mean, 61.8 mmHg; range, 36-84 mmHg). In those 4 cases, the mean right ventricle diameter and the mean tricuspid regurgitant jet velocity were, respectively,  $3.6 \pm 1.6$  cm and  $3.7 \pm 0.9$  m/s. Clinical signs of *cor pulmonale* were present in 2 patients, who were submitted to right heart catheterization, demonstrating PSAPs of 55 and 48 mmHg, respectively (the PSAP estimated by echocardiogram was 85 and 84 mmHg, respectively). Of those 2 patients, 1 evolved to death due to acute *cor pulmonale* and respiratory failure.

Eight of the patients were submitted to bronchoscopy. The bronchoscopic findings and the bronchoalveolar lavage results (tests for bacteria, fungi and acid-fast bacilli) were normal in all cases. In 3 patients, TBB demonstrated normal respiratory mucosa. In the other cases, the TBB findings were peripheral lung parenchyma with signs of previous and recent hemorrhage; small organizing focus; peripheral lung parenchyma with area of fibrosis and smooth muscle hyperplasia; and peripheral lung parenchyma without alterations. One patient did not undergo TBB, and 2 patients did not undergo bronchoscopy because they were lost to follow-up. At this writing, 1 patient was awaiting bronchoscopy.

#### Discussion

In this study, we have reported clinical and functional findings in 11 patients who presented, simultaneously, emphysema in the upper lung lobes and fibrosis in the lower lung lobes, resulting in a mixed pattern in pulmonary function tests. In the concomitance between these two diseases,  $FEV_1$  and  $FEV_1/FVC$  ratio can be normal or consistent with mild obstruction or restriction, with relatively preserved pulmonary volumes and a significant decrease in DLCO. In such patients, PH and hypoxemia can occur at rest or upon exertion.

The hyperinflation and the high compliance in the emphysematous areas compensate for the volume loss due to fibrosis, resulting in normal or slightly altered pulmonary volumes. In emphysema, due to the progressive destruction of the alveolar structures, DLCO is reduced. In IPF, the decreased DLCO occurs due to a reduction in the pulmonary capillary volume and abnormalities in the ventilation-perfusion ratio.<sup>(18)</sup> Therefore, the combination of emphysema and IPF might have an additive or synergic effect on DLCO, reducing it to the point that hypoxemia results. In patients with IPF, emphysema, even emphysema that is limited in its extent (mean, 14% of the total pulmonary volume

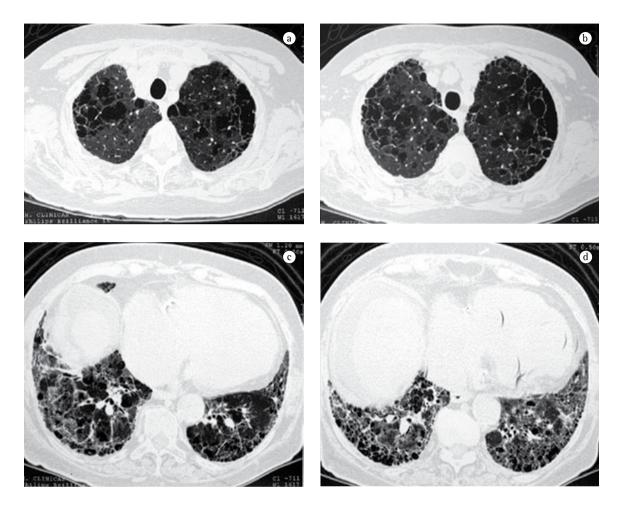

**Figure 2** – High-resolution computed tomography slices of the chest showing emphysema in the lung apices (a and b) and fibrosis, including honeycombing, in the lower regions of the lung (c and d).

in a sample of 21 such patients), has been associated with the worsening of pulmonary function test results.<sup>(19)</sup> Recently, a retrospective study evaluated the characteristics of patients who presented decreased DLCO as unique alteration in pulmonary function tests. The most frequent diagnosis in these case series studies was the combination of emphysema and IPF.<sup>(20)</sup>

The cases described in this study are similar to those reported in previous studies.<sup>(9,19,21,22)</sup> Most of our patients presented normal spirometry findings or mild obstruction, together with normal pulmonary volumes. All of the patients presented reduced DLCO. Of the 10 patients taking the six-minute walk test, 9 presented hypoxemia during exercise. In one study,<sup>(21)</sup> the characteristics of 21 patients with IPF and preserved pulmonary volumes (defined as FVC > 80%) were compared with those of 27 patients with IPF and pulmonary restriction. In the group of patients presenting preserved volumes, there was a greater proportion of males, of smokers and of individuals diagnosed with emphysema compared with the group of patients presenting pulmonary restriction. However, computed tomography scans were used to document the concomitant presence of emphysema in only 9 of the 21 patients. All of the patients evaluated in our study presented HRCT findings consistent with IPF and emphysema.

In a retrospective multicenter study, 61 patients diagnosed with concomitant emphysema and IPF

were evaluated. All were smokers and presented dyspnea on exertion. Pulmonary volumes were normal in 75% of the patients. The prevalence of pulmonary hypertension was 47% at diagnosis and 55% during follow-up. The patients were monitored for  $2.1 \pm 2.8$  years after the diagnosis. The presence of PH at diagnosis was identified as an important prognostic factor in that case series study.<sup>(22)</sup> In our study, 4 of the 11 patients (36.4%) who underwent echocardiogram presented PH at diagnosis, which was confirmed by heart catheterization in 2 cases.

In our study, all of the patients were smokers. Smoking is responsible for most cases of pulmonary emphysema<sup>(18)</sup> and might be an independent risk factor for IPF.<sup>(8)</sup> Active smoking in patients with IPF has been shown to be associated with higher values of residual volume and functional residual capacity, as well as with a greater decrease in DLCO.<sup>(23)</sup> Although the mechanism involved in the combination of emphysema and IPF remains unknown, studies suggest that smoking may be the common etiologic factor. The use of tobacco increases the release of tumor necrosis factor alpha (TNF- $\alpha$ ) in the lungs. In one animal model, overexpression of TNF- $\alpha$  was found to lead to pathological features consistent with emphysema and IPF.<sup>(24)</sup> The results of another study suggested that the same pathogenetic pathway is associated with the genesis of these two diseases.<sup>(25)</sup>

In our study, 8 patients presented digital clubbing. It is known that this finding is unrelated to emphysema. Digital clubbing that arises in adulthood, especially in a smoker, is suggestive of lung cancer. However, postinfection bronchiectasis or diagnosis of associated interstitial disease, such as in the case of our patients, are causes that should be considered in the differential diagnosis of digital clubbing in a patient with COPD.

Our study has limitations that need to be considered. The main limitation is that the cases were retrospectively identified in an active search among patients treated in the outpatient clinics specialized in interstitial lung diseases and COPD in our hospital. Retrospective studies can be biased in terms of selection (cases lost to follow-up), as well as measurement (data obtained from medical charts). Some tomographic findings, such as reticular opacities and traction bronchiectasis, were reported at a lower-than-expected frequency. Since the tomographic alterations were described using patient charts, it is possible that they do not reflect the real occurrence of findings. Another aspect that needs to be considered is that none of our patients underwent surgical lung biopsy to confirm the diagnosis. In some cases, the tomographic findings were typical, and surgical biopsy would have provided little benefit. Other patients refused to undergo this procedure. It should also be borne in mind that this procedure carries significant risk. In the largest study of patients with emphysema and IPF reported in the literature,<sup>(22)</sup> only 8 of the 61 patients evaluated were submitted to surgical biopsy. In the other case series studies,<sup>(9,19,21)</sup> none of the patients underwent such procedure. Finally, bronchoscopy with TBB or BAL to exclude alternative diagnoses was not performed in 3 patients who were lost to follow-up. In the same study mentioned above,<sup>(22)</sup> BAL was performed in only 27 of the 61 patients evaluated.

We conclude that the concomitant presence of emphysema and IPF should be acknowledged as an entity with its own characteristics, in which there is a discrepancy between the spirometry findings and the DLCO. The opposing effects that these diseases have on elastic recoil, leading to the preservation of pulmonary flows and volumes, might cause this association to go unnoticed. However, the significant decrease in DLCO, the moderate-to-severe PH, and hypoxemia on exertion demonstrated the severity of this combination. Although the concomitance of emphysema and IPF can be an incidental finding, evidence suggests that smoking induces both diseases in the same patient.

#### References

- Instituto Nacional do Câncer INCA [homepage on the Internet]. Rio de Janeiro: INCA – Ministério da Saúde, c1996-2008 [cited 2002 Dec 31]. Available from: http://www.inca. gov.br
- Calverley PM, Walker P. Chronic obstructive pulmonary disease. Lancet. 2003;362(9389):1053-61.
- Menezes AM, Jardim JR, Pérez-Padilla R, Camelier A, Rosa F, Nascimento O, et al. Prevalence of chronic obstructive pulmonary disease and associated factors: the PLATINO Study in São Paulo, Brazil. Cad Saude Publica. 2005;21(5):1565-73.
- Selman M. The spectrum of smoking-related interstitial lung disorders: the never-ending story of smoke and disease. Chest. 2003;124(4):1185-7.
- Vassallo R, Jensen EA, Colby TV, Ryu JH, Douglas WW, Hartman TE, et al. The overlap between respiratory bronchiolitis and desquamative interstitial pneumonia in pulmonary Langerhans cell histiocytosis: high -resolution CT, histologic, and functional correlations. Chest. 2003;124(4):1199-205.

- Ryu JH, Colby TV, Hartman TE, Vassallo R. Smoking-related interstitial lung diseases: a concise review. Eur Respir J. 2001;17(1):122-32.
- American Thoracic Society. Idiopathic pulmonary fibrosis: diagnosis and treatment. International consensus statement. American Thoracic Society (ATS), and the European Respiratory Society (ERS). Am J Respir Crit Care Med. 2000;161(2 Pt 1):646-64.
- Baumgartner KB, Samet JM, Stidley CA, Colby TV, Waldron JA. Cigarette smoking: a risk factor for idiopathic pulmonary fibrosis. Am J Respir Crit Care Med. 1997;155(1):242-8.
- 9. Grubstein A, Bendayan D, Schactman I, Cohen M, Shitrit D, Kramer MR. Concomitant upper-lobe bullous emphysema, lower-lobe interstitial fibrosis and pulmonary hypertension in heavy smokers: report of eight cases and review of the literature. Respir Med. 2005;99(8):948-54.
- 10. American Thoracic Society; European Respiratory Society. American Thoracic Society/European Respiratory Society International Multidisciplinary Consensus Classification of the Idiopathic Interstitial Pneumonias. This joint statement of the American Thoracic Society (ATS), and the European Respiratory Society (ERS) was adopted by the ATS board of directors, June 2001 and by the ERS Executive Committee, June 2001. Am J Respir Crit Care Med. 2002;165(2):277-304.
- Müller NL, Fraser RS, Colman NC, Paré PD. Doenças das vias respiratórias. In: Müller NL, Fraser RS, Colman NC, Paré PD, editors. Diagnóstico radiológico das doenças do tórax. Rio de Janeiro: Guanabara Koogan; 2003. pg 443-510.
- Müller NL, Fraser RS, Colman NC, Paré PD. Doenças pulmonares intersticiais crônicas. In: Müller NL, Fraser RS, Colman NC, Paré PD, editors. Diagnóstico radiológico das doenças do tórax. Rio de Janeiro: Guanabara Koogan; 2003. pg 443-510.
- 13. Sociedade Brasileira de Pneumologia e Tisiologia. Diretrizes para testes de função pulmonar 2002. J Bras Pneumol. 2002;28(Supl 3):S1-S238.
- 14. Pereira CA, Sato T, Rodrigues SC. New reference values for forced spirometry in white adults in Brazil. J Bras Pneumol 2007;33(4):397-406.
- Neder JA, Andreoni S, Castelo-Filho A, Nery LE. Reference values for lung function tests. I. Static volumes. Braz J Med Biol Res. 1999;32(6):703-17.

- Neder JA, Andreoni S, Peres C, Nery LE. Reference values for lung function tests. Ill. Carbon monoxide diffusing capacity (transfer factor). Braz J Med Biol Res. 1999;32(6):729-37.
- 17. Mahler DA, Wells CK. Evaluation of clinical methods for rating dyspnea. Chest. 1988;93(3):580-6.
- Shapiro SD, Snider GL, Rennard SI. Chronic bronchitis and emphysema. In: Murray JF, Nadel JA, editors. Murray and Nadel's textbook of respiratory medicine. Philadelphia: Saunders, 2005. p 1115-68.
- Mura M, Zompatori M, Pacilli AM, Fasano L, Schiavina M, Fabbri M. The presence of emphysema further impairs physiologic function in patients with idiopathic pulmonary fibrosis. Respir Care. 2006;51(3):257-65.
- Aduen JF, Zisman DA, Mobin SI, Venegas C, Alvarez F, Biewend M, et al. Retrospective study of pulmonary function tests in patients presenting with isolated reduction in singlebreath diffusion capacity: implications for the diagnosis of combined obstructive and restrictive lung disease. Mayo Clin Proc. 2007;82(1):48-54.
- Doherty MJ, Pearson MG, O'Grady EA, Pellegrini V, Calverley PM. Cryptogenic fibrosing alveolitis with preserved lung volumes. Thorax. 1997;52(11):998-1002.
- Cottin V, Nunes H, Brillet PY, Delaval P, Devouassoux G, Tillie-Leblond I, et al. Combined pulmonary fibrosis and emphysema: a distinct underrecognised entity. Eur Respir J. 2005;26(4):586-93.
- Schwartz DA, Merchant RK, Helmers RA, Gilbert SR, Dayton CS, Hunninghake GW. The influence of cigarette smoking on lung function in patients with idiopathic pulmonary fibrosis. Am Rev Respir Dis. 1991;144(3 Pt 1):504-6.
- 24. Lundblad LK, Thompson-Figueroa J, Leclair T, Sullivan MJ, Poynter ME, Irvin CG, et al. Tumor necrosis factoralpha overexpression in lung disease: a single cause behind a complex phenotype. Am J Respir Crit Care Med. 2005;171(12):1363-70.
- Gauldie J, Kolb M, Ask K, Martin G, Bonniaud P, Warburton D. Smad3 signaling involved in pulmonary fibrosis and emphysema. Proc Am Thorac Soc. 2006;3(8):696-702.